Mesentric fibromatosis presenting as a giant intra abdominal tumor - a case report

S S Quadri^a, Mohd Ghouse Mohiuddin^b, Fakeha Firdous^{c*}, Zohra Fatima^d

^{a, b}Associate Professor, ^cAssistant Professor, ^dPG Student, Department of Pathology, Princess Esra Hospital, Deccan College of Medical Sciences, Hyderabad, Andhra Pradesh, INDIA.

Email: drfakeha23@yahoo.co.in

Abstract

Mesentric fibromatosis a predominantly histological diagnosis has been linked to the mesentry because of its anatomic location. Giant abdominal masses from the mesentry are uncommon. A case of mesenteric fibromatosis presenting as giant intra abdominal tumor is being reported here.

Keywords: Fibromatosis, mesentry, histology, immunohistochemistry

*Address for Correspondence:

Dr. Fakeha Firdous, Princess Esra Hospital, Deccan College of Medical Sciences, Hyderabad, Andhra Pradesh, INDIA.

Email: drfakeha23@yahoo.co.in

Received Date: 13/04/2015 Revised Date: 24/04/2015 Accepted Date: 01/05/2015

Access this article online		
Quick Response Code:	Website: www.statperson.com	
(m)598(m)		
	DOI: 04 May 2015	

INTRODUCTION

Fibromatosis has been a disease of curiosity from time immemorial¹. Fibromatosis has been given many names like desmoids tumor of the abdominal wall, mesenteric fibromatosis of the small bowel, aka desmoids of the mesentry, retroperitoneal fibromatosis and fibromatosis of palm and elsewhere in the body¹⁻⁴ for each. The rate of growth of fibromatosis and histologically benign character also have compounded miss (understanding) fibromatosis. Rohan Shetty *et al*⁷ have described aggressively behaving fibromatosis of the mesentry. Tumor like presentations are not uncommon with mesenteric fibromatosis. GIST⁴ and pedunculated / parasitic fibroid are often the contenders of diagnosis preoperatively. Massive tumor presentations are uncommon¹.

AIMS AND OBJECTIVES

To report giant intra abdominal lump preoperatively diagnosed as fibroid. Per operatively confirmed

mesenteric tumor and histologically and immunohistochemically confirmed mesenteric fibromatosis.

CASE DETAILS

A 29 year old lady was admitted with an abdominal mass. The mass was extending from pelvis to epigastrium. Painless to touch and manipulation was freely mobile side to side. There was no ascitis, liver and spleen were not palpable. Pelvic examination was non-contributory. There were no masses elsewhere in the body. She was nutritionally well preserved with normal haemogram (HB-12.7 gm%)

USG ABDOMEN

Large hypo echoic solid mass arising from pelvis up to epigastrium

MRI ABDOMEN

MRI Abdomen shows a solid mass size 240x240x110 mm with both hypo and hyper intense areas. Interface with uterus was not clearly discernable. The patient was explored with preoperative diagnosis of fibroid. Exploration revealed a solid mass of size 240x240x110 mm in the mesentry of distal small bowel, and the bowel wall was stretched over the mass. There were few lymphnodes over the mesentry. The tumor was removed enmass, enblock resection of mass with end to end ileocolic anastamosis. Post operative period was uneventful.

HISTOLOGICAL EXAMINATION REVEALED

1. Predominantly spindle cell nature without significant mitotic figures.

2. Hypervascularity was seen. Mass appeared distinctly separate from small bowel.

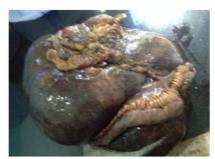

Figure 1: Gross - resected specimen

3. GIST was excluded by immunohistochemistry with negative CD34 and CD117. Beta catenin not done.

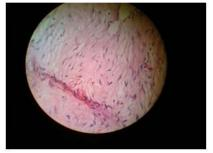

Figure 2: photo micrograph (original magnification x 40; h-e stain)

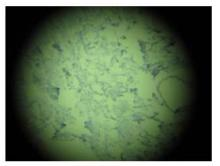

Figure 3a: IHC – cd34 – negative (40x magnification)

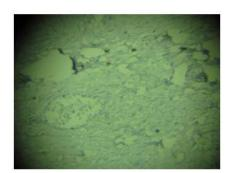

Figure 3b: IHC – cd117 – negative (40x magnification)

Table 1		
	Mesentric fibromatosis	GIST
Cell shape	Wavy, spindle	Spindle / epitheloid
Atypia	None	Variable
Growth pattern	Uniform , fascicular	Organoid and
	Official, fascicular	fascicle
Cellularity	Low to moderate	Moderate to high
Blood vessels	Regular, dilated, thin walled	Hyalinized
Keloid collagen	frequent	Absent
Skenoid fibres	Absent	present
Necrosis	absent	Present
CD 117	ve	+ ve
CD 34	ve	+ + ve
B -catenin	+ (nuclear)	ve

DISCUSSION

Mesentric tumors often are from either lymphnodes and duplication lymphatic cyst^{9,10} in infants. Mesentric fibromatosis is an uncommon entity has been labelled as sclerosing mesentritis, inflammatory pseudotumor, mesenteric desmoids and similar names². Mesentric fibromatosis a predominantly histological diagnosis has been linked to the mesentry because of its anatomic location. These tumors are basically fibrous in a nature and have overlapping features with GIST and other neoplastic and non neoplastic lesions of the mesentry^{1,4,5,6,7} fibromatosis has been mistaken for GIST

as well as pseudotumors. In the present case, these two are excluded by immunohistochemistry and lack of charecteristics of pseudotumor signs [Table 1]. Mesenteric fibromatosis has no specific age preponderance while abdominal fibromatosis (desmoids) has both female predilection and second decade preference. Mesenteric fibromatosis have been described to be associated with familial syndromes⁴. Giant abdominal masses from the mesentry are uncommon. A case report was published from Greece⁶. The size of the mass of this patient under discussion also was 80x100x120 mm and disproportionately lacked the

symptoms. The treatment of choice of mesenteric fibromatosis is surgical^{2,4,6,7}. The behaviour of mesenteric fibromatosis cannot be predicted on histology but markers like increased mitotic index, vascular infiltration, might suggest aggressive nature. A microscopic feature called melting incineration helped further established mesenteric fibromatosis. Thick walled and modular vessels, perivascular haemorrhage go more in favour of mesenteric fibromatosis. Mesenteric fibromatosis needs to be differentiated from GIST and pseudotumors. A table suggesting the differences as shown in table no. 1.

CONCLUSION

A case of mesenteric fibromatosis presenting as giant intra abdominal tumor is being reported.

REFERENCES

- Mohammed Khalid Mirza Ghari, Salman Yousuf Guraya, Amir Mounir Hussein, Moustafa Mahmoud nafady Hego. Giant Mesentric Fibromatosis: Report of a case and review of the literature. World j Gastrointest Surg 2012 march 27; 4(3): 79-82.
- Angela D. Levy, LTC, MC, USA. Fordi Rimola, MD. Anupamjit K. Mehrotra, MD. Leslie H. Sobin, MD. From the Archives of the AFIP, Benigh Fibrous Tumors and Tumorlike Lesions of the Mesentry: Radiologic Pathologic Correlation. Radiographics 2006; 26:245 – 264.
- 3. J. Janinis, m. Patriki, l. Vini, G. Arqavantinos and J.S Whelan. The pharmacological treatment of aggressive

- fibromatosis: a systematic review. Anals of Oncology 14: 181-190, 2003.
- Jaime A. Rodriguez, MD, Luis a. Guarda, MD, and Juan Rosai, MD. Mesenteric Fibromatosis with Involvement of the Gastrointestinal Tract. Am J Clin Pathol 2004; 121: 93-98.
- 5. Olgu sunumu. Mesenteric fibromatosis: A case report.
- Christos n Stoidis, Basileios G Spyropoulos, Evangelos P misiakos, Christos K Fountzilas, Panorea P Paraskeva, Constantine i Fotiadis. Surgical treatment of giant mesenteric fibromatosis presenting as a gastrointestinal stromal tumor: a case report. Stoidis *et al*, journal of medical case reports 2010, 4:314.
- Rohan Shetty, Shubha Bhat, Rajesh Ballal, pramod Makannavar and Anil kumar K. N. Aggressive Mesentric Fibromatosis: a rare case report and review of literature.NUJHS Vol.3, no.1, March 2013, ISSN 2249-7110.
- Geeta karbeet Radhakrishna, P. R. Bhat, Rajgopal K. Shenoy, Srinivas Pai, Harpreet Singh. Primary Mesenteric fibromatosis: A Case Report with Brief Review of Literature. Indian j Surg DOI 10.1007/s12262-012-0515-7.
- I.A.Jan, S. Asim, S. Ahmad, T. Barqi, A. A. Chugtai, Infantile fibromatosis presenting as a neck mass. JPMA, February 2001.
- Debner Louis P. Soft tissue, peritoneum, Retroperitoneum in pediatric surgical pathology, 2nd edition, Baltimore, USA. Williams and Wilkins 1987. PP885-90.
- Enzinger FM, Weiss SW, Fibromatosis In: Enzinger FM, Weiss SW, editor soft tissue tumor St. Louis, MO; CV mosby CO; 1995. PP 201-229.

Source of Support: None Declared Conflict of Interest: None Declared